

Multi-Detector Row Computed Tomographic Evaluation of a Rare Type of Complete Vascular Ring: Double Aortic Arch with Atretic Left Arch Distal to the Origin of Left Subclavian Artery

Ying-Ying Hung, MD¹, Yun-Ching Fu, MD, PhD², Hao-Ji Wei, MD³, I-Chen Tsai, MD, PhD^{1, 4}, Clayton Chi-Chang Chen, MD^{1, 5}

¹Department of Radiology, Taichung Veterans General Hospital, Taichung 407, Taiwan; ²Section of Pediatric Cardiology, Department of Pediatrics, Taichung Veterans General Hospital, Taichung 407, Taiwan; ³Section of Cardiovascular Surgery, Cardiovascular Center, Taichung Veterans General Hospital, Taichung 407, Taiwan; ⁴Department of Medical Imaging, Show Chwan Memorial Hospital and Chang Bing Show Chwan Memorial Hospital, Changhua 500, Taiwan; ⁵Department of Radiological Technology and Graduate Institute of Radiological Science, Central Taiwan University of Science and Technology, Taichung 406, Taiwan

Double aortic arch with an atretic left arch distal to the origin of left subclavian artery was diagnosed with multi-detector row computed tomography (MDCT) in two children with dysphagia. This rare type of complete vascular ring is clinically important because it may be confused with right aortic arch in mirror imaging. Anatomic details of this rare type of complete vascular ring demonstrated on MDCT facilitated appropriate surgical treatment.

Index terms: *Computed tomography; Vascular ring; Double aortic arch*

INTRODUCTION

Double aortic arch with atretic left arch distal to the origin of left subclavian artery (LSCA) is a rare type of vascular ring, and it can be easily confused with the more common type of vascular anomaly, right aortic arch with mirror branching. We present two pediatric cases with this type of vascular ring and images from multi-detector row computed tomography (MDCT), which accurately disclosed the anatomic structure.

Received January 3, 2013; accepted after revision April 4, 2013. This report was supported in part by Taichung Veterans General Hospital under grants TCVGH-995502C, 995503C, 995504D, and 995505D.

Corresponding author: I-Chen Tsai, MD, PhD, Department of Medical Imaging, Show Chwan Memorial Hospital, No. 542, Sec. 1, Chung Shan Rd., Changhua 500, Taiwan.

• Tel: (886) 939-762731 • Fax: (886) 4-23592639

• E-mail: sillyduck.radiology@gmail.com

This is an Open Access article distributed under the terms of the Creative Commons Attribution Non-Commercial License (<http://creativecommons.org/licenses/by-nc/3.0>) which permits unrestricted non-commercial use, distribution, and reproduction in any medium, provided the original work is properly cited.

CASE REPORTS

Case 1

The first patient was a 16-year-old girl who presented difficulty swallowing, which had persisted for 3 years. Barium esophagography (Fig. 1A) revealed posterior indentation of the middle esophagus so MDCT was arranged to delineate the anatomical details of the aortic arch.

The scan was done with a 40-detector-row CT scanner (Brilliance 40; Philips, Best, the Netherlands) according to a protocol published in the literature (1). The scan was interpreted on a dedicated MDCT workstation (Extended Brilliance Workspace; Philips, Best, the Netherlands).

Multi-detector row computed tomography imaging study disclosed apparent right aortic arch with ascending aorta giving origin to a left innominate artery as first branch, which was followed by right common carotid artery and right subclavian artery (RSCA), and a blind-end diverticulum arising from descending aorta (D-aorta) with tip toward the left side (Fig. 1B). A small protruding pouch was also noted over proximal left pulmonary artery. Proximity of the small pouch over pulmonary artery, descending aortic

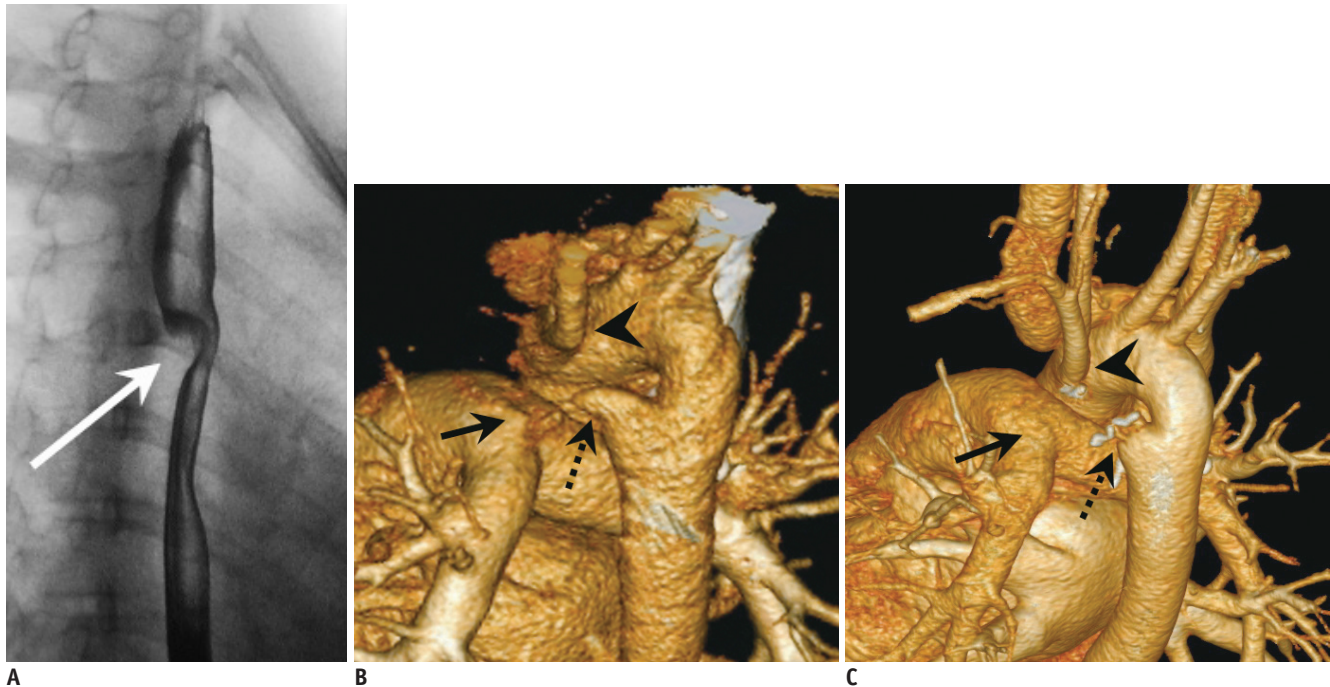

Fig. 1. Key medical images of case 1.

A. Double contrast esophagogram of Case 1. Left posterior oblique view of esophagus revealed posterior indentation over middle portion (arrow). Pre- and post-operational multi-detector row computed tomography images of Case 1. **B.** Posterior volume rendering image shows proximity of posteroinferiorly distorted LSCA (arrowhead), descending aortic diverticulum (dashed arrow), and pulmonary artery pouch (arrow) before surgery. **C.** Posterior volume rendering image one year after division and oversewing. Upward migration of LSCA (arrowhead) and separation of descending aorta diverticulum (dashed arrow) and pulmonary artery pouch (arrow) are shown. LSCA = left subclavian artery

diverticulum, and posteroinferiorly distorted LSCA on CT suggested presence of fibrous tissue connecting these three structures.

Fibrous cord between LSCA and descending aortic diverticulum was confirmed during the surgery, and thus, the double aortic arch with left arch atresia distal to the origin of LSCA (distal left arch atresia) was the final diagnosis rather than the right aortic arch with mirror branching. In addition, left ligamentum arteriosum arising from the small pouch to the fibrous cord was also noted. The surgeons transected both the fibrous cord and ligamentum arteriosum to separate the proximity. After the operation, no specific complications occurred and the patient reported that food swallowing was improved. The follow-up MDCT one year later revealed upward migration of the LSCA without inferior tethering to descending aortic diverticulum, which meant that the ring comprising the “double aortic arch” was no longer present, thereby releasing the trachea and esophagus (Fig. 1C).

Case 2

The second patient was a 3-year-old girl who suffered from failure to thrive and had recurrent respiratory

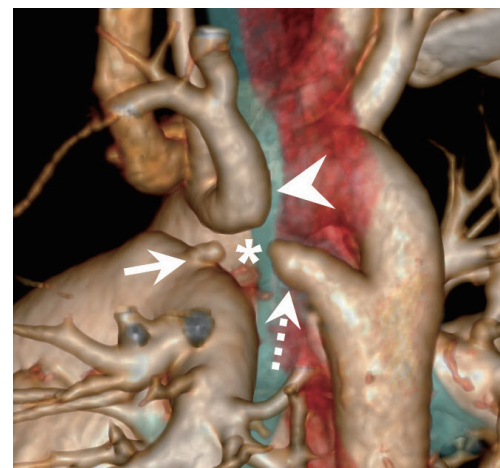

Fig. 2. Multi-detector row computed tomography image of Case 2. Posterior volume rendering image. Proximity of posteroinferiorly distorted left subclavian artery (arrowhead), descending aortic diverticulum (dashed arrow) and pulmonary artery pouch (arrow) suggests fibrous connection (*) among these structures, and demonstrates double aortic arch with atretic left aortic arch distal to origin of left subclavian artery.

infections. Results of barium esophagography suggested evidence of vascular ring.

Multi-detector row computed tomography was conducted with similar settings to those used with the first patient

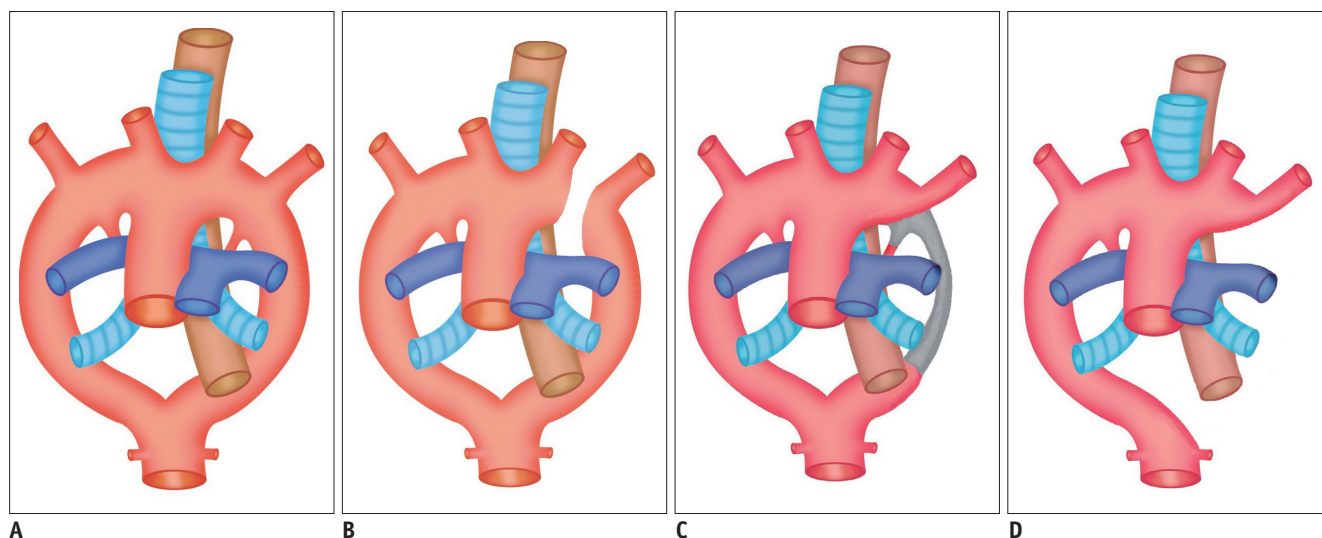

Fig. 3. Schematic figure of vascular ring.

A. Double aortic arch is one of most common causes of vascular ring. **B.** Right aortic arch with aberrant left subclavian artery from diverticulum of Kommerell also results in vascular ring. **C.** Double aortic arch with atretic left aortic arch distal to origin of left subclavian artery is rare type of vascular ring. **D.** Right aortic arch with mirror image branching does not comprise vascular ring, but mimics vascular ring type of double aortic arch with atretic left aortic arch distal to origin of left subclavian artery (**C**).

(1), and the same vascular anomaly was revealed with a more significant anatomic continuity among the LSCA, descending aortic diverticulum, and pouch over pulmonary artery. Furthermore, compressed trachea and esophagus were also revealed after post-processing with volume rendering (Fig. 2). Double aortic arch with distal left arch atresia was diagnosed, and the small pouch over pulmonary artery suggested a ductal diverticulum.

DISCUSSION

The arch anomaly described here - double aortic arch with an atretic left aortic arch distal to the left origin of subclavian artery - is rare (2), and a few cases were revealed by echocardiography combined with angiography or magnetic resonance imaging (MRI) alone (2-4). One case was diagnosed by MDCT in a recent article (5). Our cases provide further pre- and post-operative CT images for comparison and demonstrate the value of MDCT in diagnosis and follow-up. A vascular ring may be diagnosed by barium esophagography, echocardiography, conventional angiography, MRI, and computed tomography. However, MDCT is a superior imaging modality as it provides more detailed information, including vascular structures and spatial relationships to adjacent organs, especially the airways (5). MDCT combined with various post-processing options, such as volume rendering, maximum intensity projection, and multiplanar reformations can delineate

details in the compressed trachea, esophagus, and the vascular ring, even in cases in which the ring comprises atretic aortic arch and ligamentum arteriosum (5).

According to the Edward's hypothetic double aortic arch system, aortic arch anomaly is caused by failure of regression, or regression at an abnormal site of the fourth aortic arch (6). Vascular ring may be caused by anomalies of the aortic arch and pulmonary artery. The most common forms are double aortic arch and right aortic arch with aberrant LSCA (Fig. 3A, B), and the less common forms are anomalous innominate artery, anomalous RSCA, and pulmonary sling (4, 7). Sometimes a portion of double aortic arch may be atretic with formation of a fibrous cord, and the vascular structure has the appearance of right aortic arch with mirror branching (Fig. 3C, D), which does not typically comprise a complete vascular ring (2), resulting in delays of surgical correction.

The application of MDCT imaging with volume-rendering enabled the authors to distinguish double aortic arch with atretic left arch from other aortic arch anomalies. Evidence of an inferior convexity of the LSCA and a descending aortic diverticulum suggested the presence of an imperforate vessel or fibrous cord connecting the structures. In our cases, pre-operative imaging by MDCT was proven to be highly accurate and provided valuable information which facilitated surgical planning. In addition, MDCT was used to confirm change in post-operative vascular structure with significant improvements at the 1-year follow-up.

REFERENCES

1. Tsai IC, Lee T, Chen MC, Tsai WL, Lin PC, Liao WC. Homogeneous enhancement in pediatric thoracic CT aortography using a novel and reproducible method: contrast-covering time. *AJR Am J Roentgenol* 2007;188:1131-1137
2. Schlesinger AE, Krishnamurthy R, Sena LM, Guillerman RP, Chung T, DiBardino DJ, et al. Incomplete double aortic arch with atresia of the distal left arch: distinctive imaging appearance. *AJR Am J Roentgenol* 2005;184:1634-1639
3. Holmes KW, Bluemke DA, Vricella LA, Ravekes WJ, Kling KM, Spevak PJ. Magnetic resonance imaging of a distorted left subclavian artery course: an important clue to an unusual type of double aortic arch. *Pediatr Cardiol* 2006;27:316-320
4. Hong YT, Fu YC, Chen CH, Jan SL, Wang TM, Chang Y, et al. Vascular ring due to double aortic arch with atretic left arch and left ligamentum arteriosum: report of one case. *Acta Paediatr Taiwan* 2003;44:168-170
5. Kellenberger CJ. Aortic arch malformations. *Pediatr Radiol* 2010;40:876-884
6. Edwards JE. Anomalies of the derivatives of the aortic arch system. *Med Clin North Am* 1948;32:925-949
7. Türkvatan A, Büyükbayraktar FG, Olçer T, Cumhuri T. Congenital anomalies of the aortic arch: evaluation with the use of multidetector computed tomography. *Korean J Radiol* 2009;10:176-184