

Pseudoachalasia: A peculiar case report and review of the literature

Salvatore Maria Antonio Campo, Angelo Zullo, Chiara Maria Scandavini, Barbara Frezza, Paola Cerro, Genoveffa Balducci

Salvatore Maria Antonio Campo, Angelo Zullo, Gastroenterology and Digestive Endoscopy Unit, Nuovo Regina Margherita Hospital, 00153 Rome, Italy
Chiara Maria Scandavini, Barbara Frezza, Genoveffa Balducci, Department of Surgery, S. Andrea University, 00189 Rome, Italy

Paola Cerro, Radiology Unit, Nuovo Regina Margherita Hospital, 00153 Rome, Italy

Author contributions: Campo SMA and Zullo A designed the report; Scandavini CM and Frezza B were the attending doctors for the patient; Balducci G organized the report and followed up the patient; Cerro P performed image diagnosis; Campo SMA wrote the paper; all authors critically approved the final version to be published.

Correspondence to: Salvatore Maria Antonio Campo, MD, Gastroenterology and Digestive Endoscopy Unit, Nuovo Regina Margherita Hospital, Via Morosini, 30, 00153 Rome, Italy. salvatorecampo@yahoo.com

Telephone: +39-6-58446608 Fax: +39-6-58446533

Received: May 23, 2013 Revised: August 1, 2013

Accepted: August 8, 2013

Published online: September 16, 2013

Abstract

Pseudoachalasia is a rare secondary achalasia, which accounts for only a small subgroup of patients. We describe a 77-year-old woman with recent onset of dysphagia and typical esophageal manometric findings of achalasia. Moreover, esophageal manometric findings of vascular compression at 36 cm from the nose were associated with dysphagia. An upper endoscopy showed the absence of lesions both in the esophagus and gastro-esophageal junction, whilst a 15-mm ulcer on the gastric angulus was detected. The gastric ulcer resulted in being a diffuse signet ring cell carcinoma at histology, suggesting pseudoachalasia. An abdominal computed tomography scan showed an irregular concentric thickening of the gastro-esophageal junction

wall extending for 7 cm and a dilated ascending thoracic aorta with no presence of the inferior vena cava, with an enlarged azygos as the source of vascular compression of esophagus. Moreover, cardia involvement from diffuse signet ring cell carcinoma of the gastric angulus was also recognized as the cause of dysphagia. The cancer was not suitable for a surgical approach in an old patient with cardiovascular comorbidities and support therapy was started. In our ambulatory series, pseudoachalasia was eventually diagnosed in 4.7% of 234 consecutive patients with esophageal manometric finding suggestive of achalasia. We also reviewed cases in the literature and aimed to evaluate the reported causes of pseudoachalasia.

© 2013 Baishideng. All rights reserved.

Key words: Pseudoachalasia; Achalasia; Esophageal vascular compression; Thoracic aorta; Azygos vein

Core tip: Typical esophageal dysmotility can be observed in pseudoachalasia, a secondary form of achalasia mostly due to cancer or even benign tumors, post-operative complications or paraneoplastic syndromes. Dysphagia is frequently observed in subjects with pseudoachalasia. We describe a peculiar case where dysphagia could be due to a vascular compression of the esophagus rather than involvement of the esophagus at the gastro-esophageal junction from gastric neoplasia. The less invasive therapeutic option should be proposed in an old patient. The reviews of our cases of pseudoachalasia and the literature are included.

Campo SMA, Zullo A, Scandavini CM, Frezza B, Cerro P, Balducci G. Pseudoachalasia: A peculiar case report and review of the literature. *World J Gastrointest Endosc* 2013; 5(9): 450-454 Available from: URL: <http://www.wjgnet.com/1948-5190/full/v5/i9/450.htm> DOI: <http://dx.doi.org/10.4253/wjge.v5.i9.450>

INTRODUCTION

Pseudoachalasia is a secondary form of achalasia which accounts for up to 4% of patients with achalasia-like syndrome, with symptoms, radiographic and esophageal manometric findings that mimic primary achalasia^[1]. It was first recognized by Ogilvie^[2] in 1947 as a form of achalasia due to involvement of the cardia region from gastric adenocarcinoma. Achalasia is a rare esophageal motor disorder with an estimated annual incidence of 1 per 100000 individuals. The pathophysiology of achalasia consists of loss of inhibitory neurons of the myenteric plexus in the esophageal wall^[3-7]. Likely, it is believed to be the result of a slowly progressive process affecting the neural control of lower esophageal sphincter (LES) relaxation, with consequent symptoms, dysphagia, regurgitation, chest pain and weight loss, indistinguishable from those in pseudoachalasia. Patients with idiopathic achalasia or pseudoachalasia are not rarely misdiagnosed as having other diseases, such as gastro-esophageal reflux or stricture^[8-11]. So far, Chaga's disease, intestinal pseudo-obstruction, amyloidosis, surgery (post vagotomy, post fundoplication), pancreatic pseudocyst and cardia cancer have been identified as types of pseudoachalasia^[12-15]. We describe a peculiar case of pseudoachalasia and review data reported in literature.

CASE REPORT

A 77-year-old woman, with previous acute myocardial infarction, was suffering with hypertension and mild depression for which she was taking angiotensin converting enzyme inhibitor, serum serotonin reuptake inhibitor and low-dose aspirin. Because of swallowing difficulties of solids and liquids for the last 3 mo, with recent recurrent vomiting episodes and a 9-kg weight loss, she underwent a barium study which showed an enlarged esophagus, with a characteristic tapered narrowing of the lower end, producing a "rat tail" appearance. However, an upper endoscopy showed an absence of lesions, both in the esophagus and gastro-esophageal junction, whilst a 15-mm ulcer on the gastric angulus was detected. While waiting for histological assessment of the gastric ulcer, a conventional esophageal manometric study was performed to rule out achalasia.

Esophageal manometry was done with a 8-lumen pneumo hydraulically infused catheter using external transducers with an ambulatory stationary recording system (Mui Scientific, Ontario, Canada), as previously described^[16]. Four distal radially oriented leads were used to identify and measure LES pressure by the use of the station withdrawal method. Peristalsis was considered absent if both extrapolated onsets and the peaks of waves at 5 cm, 10 cm and 15 cm above the LES after swallow of 5 mL water were not in sequence, *i.e.*, simultaneous contractions. The tracing was also examined for evidence of vascular compression, which may be diagnosed when a localized area of elevated intra-esophageal resting pressure of at least 4 mmHg with superimposed

cyclic pressure spikes with a frequency of 60-100/min is observed^[17]. This segment of vascular compression was also assessed for evidence of relaxation to resting intra-esophageal pressure in response to wet swallows.

In detail, manometric findings were typical of achalasia with LES pressure of 38 mmHg (range of normal values between 10 mmHg and 30 mmHg), decreased LES relaxation and the absence of peristalsis with simultaneous contractions in the esophageal body. Moreover, elevated intra-esophageal resting pressure of 22 mmHg at 36 cm from the nose with superimposed cyclic pressure spikes with a frequency of 88/min was registered (Figure 1). Absence of relaxation in response to swallows on manometric tracing with evidence of vascular compression of the esophagus was found in our patient and considered to be the cause of dysphagia^[17]. The gastric ulcer resulted in being a diffuse signet ring cell carcinoma at histology and a computed tomography (CT) scan disclosed a dilated ascending thoracic aorta with no presence of the inferior vena cava with azygos continuation (Figure 2) as the source of vascular compression of the esophagus. In addition, an irregular concentric thickening of the gastro-esophageal junction wall extending for 7 cm was documented and recognized as the cause of dysphagia from mechanical obstruction in the more distal esophagus. The tumor mass also involved the left diaphragmatic pillar with the adjacent adipose tissue. Such a feature was consistent with diagnosis of pseudoachalasia, as shown by esophageal manometry^[18]. The cancer was not suitable for a surgical approach in an old patient with cardiovascular comorbidities and support therapy was started.

Our ambulatory series

By reviewing medical records of outpatients with dysphagia referred to our ambulatory series to perform conventional esophageal manometry, we computed 234 consecutive patients with achalasia. Of these, 11 (4.7%) patients were eventually diagnosed with pseudoachalasia due to different causes (Table 1). No manometric findings of esophageal vascular compression were detected in the manometric tracings.

Literature review

A computer-assisted search was performed using PubMed, with the limitation of English language and from June 1968 to June 2012, by using the exploded medical subject heading term "pseudoachalasia". Boolean operators (NOT, AND and OR) also were used in succession to narrow and widen the search. Manual searches of reference lists from identified relevant articles were performed to identify any additional studies that might have been missed. Overall, we identified 155 publications reporting data of 302 patients diagnosed with pseudoachalasia. As shown in Table 2, primary malignancies of the esophagus or esophago-gastric junction accounted for 50% of cases of secondary achalasia. This was followed by secondary malignancies (18%), such as metastases

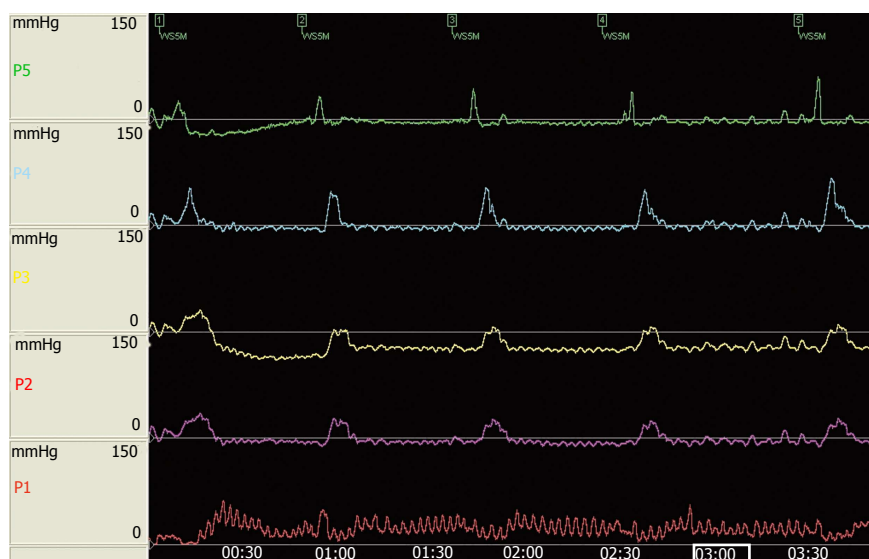

Figure 1 Esophageal manometric findings of elevated intra-esophageal resting pressure > 4 mmHg, localized at 36 cm from the nose, with superimposed cyclic pressure spikes with a frequency of 60-100/min with absence of relaxation in response to swallow (see P1 in the second swallow), typical of esophageal vascular compression.

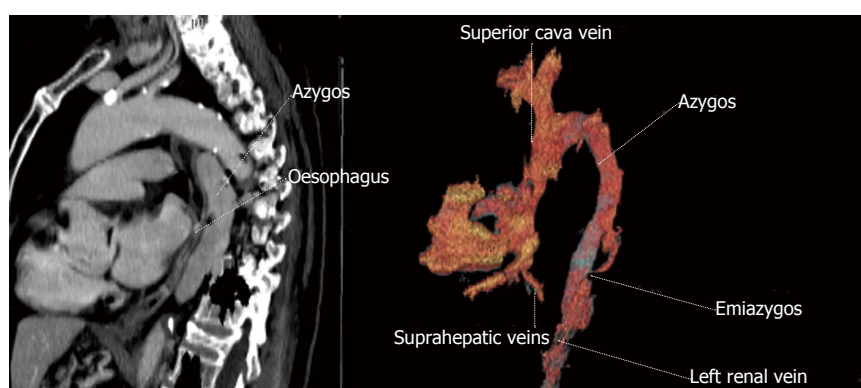

Figure 2 Computed tomography view of a dilated ascending thoracic aorta with no presence of the inferior vena cava with azygos continuation, cause of the vascular compression of esophagus.

Table 1 Clinical features in 11 patients with pseudoachalasia

Age (yr)	Sex	Duration of dysphagia (mo)	Etiology	Treatment
83	M	5	Esophageal adenocarcinoma	Radiotherapy
82	F	3	Cardia adenocarcinoma	Esophageal metal stent
79	M	7	Gastric carcinoma	Supportive therapy
77	F	2	Gastric carcinoma	Radiotherapy
75	M	8	Cardia adenocarcinoma	Chemotherapy
74	M	9	Gastric carcinoma	Surgery
71	M	4	Mediastinal tumor	Radiotherapy
69	F	5	Cardia carcinoma	Chemotherapy
69	M	3	Pancreatic tumor	Chemotherapy
68	M	6	Lung adenocarcinoma	Surgery
52	F	12	Stricture post-fundoplication	Surgery

M: Male; F: Female.

(12%), which primarily originated from lung and breast. Benign causes, including mesenchymal tumors, secondary amyloidosis and peripheral neuropathy accounted for 14% of patients with pseudoachalasia. In 12%, the motor abnormality occurred as a consequence of gastro-esophageal surgery, namely anti-reflux surgery. Rare causes of pseudoachalasia were neurological disorders (3.5%) or paraneoplastic syndromes (2.5%) in the context of small-

Table 2 Causes of pseudoachalasia reported in the literature

Cause	n (%)
Cardia-esophageal adenocarcinoma	156 (50)
Secondary malignancy	59 (19)
Benign lesions	45 (14)
Postoperative complications	35 (11)
Diseases of central nervous system	11 (3.5)
Paraneoplastic syndromes	7 (2.5)

cell carcinoma, bronchial carcinoid, gastric carcinoma and pleural mesothelioma. However, none of these paraneoplastic syndromes was associated with mediastinal or esophageal infiltration by the primary tumor.

DISCUSSION

Pseudoachalasia is a rare disease which accounts for only a small subgroup of patients with dysphagia. Owing to the lack of a large series, there are no reliable epidemiological data on the incidence and prevalence of the disease. In our series, 4.7% of patients who fulfil the manometric criteria of achalasia were eventually diagnosed with a malignant disease, directly or indirectly involving the cardia, or following anti-reflux surgery. Two patterns of tumor involvement have been described^[19]. The most

common type consists of malignant stricture of the cardia which acts as a physical barrier to the passage of food. A less frequent type is strictly related to the malignant submucosal infiltration with secondary impairment of inhibitory neurons of the esophageal myenteric plexus by tumor cells, which let the manometric pattern of achalasia be stable even after any treatment^[20]. Indeed, many malignancies as common causes of pseudoachalasia directly involve the esophageal myenteric plexus by neoplastic cells infiltrating the mucosa at the cardia as the main pathogenetic mechanism^[21-26]. Moreover, neuronal degeneration distant from the primary tumor site with reduction in ganglion cells in the dorsal nucleus of the vagal nerve or in the vagal nerve itself has been also proposed^[27]. This interaction of tumor factors with the esophageal neuronal plexus without a direct infiltration of the esophago-gastric junction, even infrequently, and serological antineuronal nuclear antibody can be detected in these patients, suggesting a paraneoplastic syndrome. Another form of pseudoachalasia occurs following anti-reflux surgery^[14]. Three explanations have been proposed: misdiagnosed idiopathic achalasia with evidence of dysphagia just after surgery, achalasia occasionally developing for the underlying gastro-esophageal reflux, and development of scar tissue and/or an overly tight fundic wrap.

Pseudoachalasia needs to be excluded in old patients (> 60 years) with a short duration of symptoms (< 1 year) and substantial weight loss. It might be difficult to diagnose in an early phase because of the low diagnostic yield of either barium and endoscopy studies, with a false-negative rate up to 25% for endoscopic biopsies to diagnose cancer being reported^[28,29]. Moreover, even although the role of the CT scan has been described as useful, the normal findings of either biopsy or CT scan results should not lead to complete reassurance of a benign etiology^[30]. Endoscopic ultrasound can provide the level of tumor invasion and possible spread to regional lymph nodes, but shows a low accuracy in differentiating mucosal from submucosal lesions at the lower esophagus or gastro-esophageal junction and only repeated studies or even surgical exploration may point to the diagnosis of pseudoachalasia^[31]. Esophageal manometry remains the current gold standard to diagnose esophageal motor disorder, both in idiopathic achalasia and pseudoachalasia, which includes an abnormal relaxation of the LES and absence of peristalsis in the esophageal body^[5].

Since the major mechanism producing pseudoachalasia is undoubtedly a mechanical obstruction of the distal esophagus which causes esophageal dilation, the removal of this obstruction either by surgery and/or chemotherapy and/or radiation can be the goal of treatment in some cases. It often allows the return of normal peristalsis into the esophagus^[32]. However, in many patients with pseudoachalasia, the esophageal motor abnormalities have been found to be stable even after a radical treatment of the neoplasia. Recently, the use of expandable metal stents has been proposed as an additional

therapeutic option in selected cases of pseudoachalasia when palliation is required in patients not suitable for surgery^[33-36].

We report a case of pseudoachalasia in an old woman with recent onset of symptoms with substantial weight loss. Barium study, esophageal manometric findings typical of achalasia and manometric findings of vascular compression at 36 cm from the nose were observed. Abdominal CT scan showed a dilated ascending thoracic aorta with no presence of the inferior vena cava with enlarged azygos. Moreover, an irregular concentric thickening of the gastro-esophageal junction wall from diffuse signet ring cell carcinoma of the gastric angulus was also documented, suggesting secondary achalasia.

Our patient represents a typical case of pseudoachalasia due to a gastric tumor. We considered it peculiar because dysphagia could be due to esophageal vascular compression with an elevated intra-esophageal resting pressure of 22 mmHg at 36 cm from the nose with absence of relaxation to resting intra-esophageal pressure in response to swallows. However, cardia involvement from the tumor mass originating from the gastric angulus, which resulted in being diffuse signet ring cell carcinoma, could also cause dysphagia. Moreover, no cases of pseudoachalasia have been described in the literature associated with esophageal vascular compression.

In conclusion, a secondary form of achalasia may diagnose a small subgroup of patients with dysphagia. Esophageal manometric study must be considered in conjunction with a careful barium study, CT scans and an accurate endoscopic examination in these subjects as diagnostic tests. A vascular compression of the esophageal body could cause dysphagia, which in our case was associated with mechanical obstruction of the cardia from a tumor mass originating from the angulus in the stomach. The less invasive therapeutic option should be proposed in an old patient with comorbidities with a short life expectancy in terms of acceptable quality of life and low risk procedure in respect to other more invasive and complex, even more appropriate treatments.

REFERENCES

- 1 **Tucker HJ**, Snape WJ, Cohen S. Achalasia secondary to carcinoma: manometric and clinical features. *Ann Intern Med* 1978; **89**: 315-318 [PMID: 686541 DOI: 10.7326/0003-4819-89-3-315]
- 2 **Ogilvie H**. The early diagnosis of cancer of the oesophagus and stomach. *Br Med J* 1947; **2**: 405-407 [PMID: 20263258 DOI: 10.1136/bmj.2.4523.405]
- 3 **Reynolds JC**. Prokinetic agents: a key in the future of gastroenterology. *Gastroenterol Clin North Am* 1989; **18**: 437-457 [PMID: 2668178]
- 4 **Vaezi MF**, Richter JE. Diagnosis and management of achalasia. American College of Gastroenterology Practice Parameter Committee. *Am J Gastroenterol* 1999; **94**: 3406-3412 [PMID: 10606295]
- 5 **Spechler SJ**, Castell DO. Classification of oesophageal motility abnormalities. *Gut* 2001; **49**: 145-151 [PMID: 11413123 DOI: 10.1136/gut.49.1.145]
- 6 **Campo SMA**, Balsamo G, Zullo A, Hassan C, Morini S.

- Management of idiopathic achalasia: drugs, balloon or knife? *Expert Opin Ther Pat* 2004; **14**: 367-375 [DOI: 10.1517/13543776.14.3.367]
- 7 Rohof WO, Boeckstaens GE. Treatment of the patient with achalasia. *Curr Opin Gastroenterol* 2012; **28**: 389-394 [PMID: 22508324 DOI: 10.1097/MOG.0b013e328353af8f]
- 8 Rosenzweig S, Traube M. The diagnosis and misdiagnosis of achalasia. A study of 25 consecutive patients. *J Clin Gastroenterol* 1989; **11**: 147-153 [PMID: 2738356 DOI: 10.1097/0004836-198904000-00007]
- 9 Tracey JP, Traube M. Difficulties in the diagnosis of pseudoachalasia. *Am J Gastroenterol* 1994; **89**: 2014-2018 [PMID: 7942729]
- 10 Traube M. The acid achalasia association. *J Clin Gastroenterol* 2002; **34**: 382-384 [PMID: 11907348 DOI: 10.1097/00004836-200204000-00002]
- 11 Kessing BF, Bredenoord AJ, Smout AJ. Erroneous diagnosis of gastroesophageal reflux disease in achalasia. *Clin Gastroenterol Hepatol* 2011; **9**: 1020-1024 [PMID: 21683804 DOI: 10.1016/j.cgh.2011.04.022]
- 12 Foster PN, Stewart M, Lowe JS, Atkinson M. Achalasia like disorder of the oesophagus in von Recklinghausen's neurofibromatosis. *Gut* 1987; **28**: 1522-1526 [PMID: 3123332 DOI: 10.1136/gut.28.11.1522]
- 13 Robertson CS, Griffith CD, Atkinson M, Hardcastle JD. Pseudoachalasia of the cardia: a review. *J R Soc Med* 1988; **81**: 399-402 [PMID: 3045313]
- 14 Chuah SK, Kuo CM, Wu KL, Changchien CS, Hu TH, Wang CC, Chiu YC, Chou YP, Hsu PI, Chiu KW, Kuo CH, Chiou SS, Lee CM. Pseudoachalasia in a patient after truncal vagotomy surgery successfully treated by subsequent pneumatic dilations. *World J Gastroenterol* 2006; **12**: 5087-5090 [PMID: 16937515]
- 15 Benjelloun M, Peng CL, Héritier F, Roger M. [Pseudoachalasia due to amyloidosis treated by botulinum toxin]. *Rev Med Interne* 2007; **28**: 188-190 [PMID: 17175073 DOI: 10.1016/j.revmed.2006.11.016]
- 16 Campo S, Morini S, Re MA, Monno D, Lorenzetti R, Moscatelli B, Bologna E. Esophageal dysmotility and gastroesophageal reflux in intrinsic asthma. *Dig Dis Sci* 1997; **42**: 1184-1188 [PMID: 9201082]
- 17 Stagias JG, Ciarolla D, Campo S, Burrell MI, Traube M. Vascular compression of the esophagus: a manometric and radiologic study. *Dig Dis Sci* 1994; **39**: 782-786 [PMID: 8149844 DOI: 10.1007/BF02087424]
- 18 Martínez C, Targarona EM, Sainz S, Cerdán G, Novell J, Trias M. Pseudoachalasia: a diagnosis to consider in the assessment of dysphagia. *Gastroenterol Hepatol* 2000; **23**: 14-15 [PMID: 10726378]
- 19 Kahrilas PJ, Kishk SM, Helm JF, Dodds WJ, Harig JM, Hogan WJ. Comparison of pseudoachalasia and achalasia. *Am J Med* 1987; **82**: 439-446 [PMID: 3548347 DOI: 10.1016/0002-9343(87)90443-8]
- 20 Rozman RW, Achkar E. Features distinguishing secondary achalasia from primary achalasia. *Am J Gastroenterol* 1990; **85**: 1327-1330 [PMID: 2220723]
- 21 Helm JF, Dodds WJ, Hogan WJ, Arndorfer RC. Carcinoma of the cardia masquerading as idiopathic achalasia. *Gastroenterology* 1982; **82**: 1082A
- 22 Ponce J, Garrigues V, Nos P, García E, Siles S, del Val A. [Esophageal pseudoachalasia related to a neoplasm]. *Rev Esp Enferm Dig* 1993; **83**: 1-4 [PMID: 8452698]
- 23 Song CW, Chun HJ, Kim CD, Ryu HS, Hyun JH, Kahrilas PJ. Association of pseudoachalasia with advancing cancer of the gastric cardia. *Gastrointest Endosc* 1999; **50**: 486-491 [PMID: 10502168 DOI: 10.1016/S0016-5107(99)70070-2]
- 24 Moonka R, Pellegrini CA. Malignant pseudoachalasia. *Surg Endosc* 1999; **13**: 273-275 [PMID: 10064763 DOI: 10.1007/s004649900962]
- 25 Gockel I, Eckardt VF, Schmitt T, Junginger T. Pseudoachalasia: a case series and analysis of the literature. *Scand J Gastroenterol* 2005; **40**: 378-385 [PMID: 16028431 DOI: 10.1080/00365520510012118]
- 26 Portale G, Costantini M, Zaninotto G, Ruol A, Guirrola E, Rampado S, Ancona E. Pseudoachalasia: not only esophago-gastric cancer. *Dis Esophagus* 2007; **20**: 168-172 [PMID: 17439602 DOI: 10.1111/j.1442-2050.2007.00664.x]
- 27 Liu W, Fackler W, Rice TW, Richter JE, Achkar E, Goldblum JR. The pathogenesis of pseudoachalasia: a clinicopathologic study of 13 cases of a rare entity. *Am J Surg Pathol* 2002; **26**: 784-788 [PMID: 12023584 DOI: 10.1097/00000478-200206000-00013]
- 28 Vilgrain V, Mompont D, Palazzo L, Menu Y, Gayet B, Ollier P, Nahum H, Fekete F. Staging of esophageal carcinoma: comparison of results with endoscopic sonography and CT. *AJR Am J Roentgenol* 1990; **155**: 277-281 [PMID: 2115251 DOI: 10.2214/ajr.155.2.2115251]
- 29 Woodfield CA, Levine MS, Rubesin SE, Langlotz CP, Laufer I. Diagnosis of primary versus secondary achalasia: reassessment of clinical and radiographic criteria. *AJR Am J Roentgenol* 2000; **175**: 727-731 [PMID: 10954457 DOI: 10.2214/ajr.175.3.1750727]
- 30 Iyer R, Dubrow R. Imaging of esophageal cancer. *Cancer Imaging* 2004; **4**: 125-132 [PMID: 18250021 DOI: 10.1102/1470-7330.2004.0022]
- 31 Rampado S, Bocus P, Battaglia G, Ruol A, Portale G, Ancona E. Endoscopic ultrasound: accuracy in staging superficial carcinomas of the esophagus. *Ann Thorac Surg* 2008; **85**: 251-256 [PMID: 18154819 DOI: 10.1016/j.athoracsur.2007.08.021]
- 32 Menin R, Fisher RS. Return of esophageal peristalsis in achalasia secondary to gastric cancer. *Dig Dis Sci* 1981; **26**: 1038-1044 [PMID: 7297373 DOI: 10.1007/BF01314770]
- 33 Mukherjee S, Kaplan DS, Parasher G, Sipple MS. Expandable metal stents in achalasia--is there a role? *Am J Gastroenterol* 2000; **95**: 2185-2188 [PMID: 11007215]
- 34 De Palma GD, Iovino P, Masone S, Persico M, Persico G. Self-expanding metal stents for endoscopic treatment of esophageal achalasia unresponsive to conventional treatments. Long-term results in eight patients. *Endoscopy* 2001; **33**: 1027-1030 [PMID: 11740645 DOI: 10.1055/s-2001-18933]
- 35 Verschuur EM, Repici A, Kuipers EJ, Steyerberg EW, Siersema PD. New design esophageal stents for the palliation of dysphagia from esophageal or gastric cardia cancer: a randomized trial. *Am J Gastroenterol* 2008; **103**: 304-312 [PMID: 17900325]
- 36 Campo SM, Lorenzetti R, de Mattheis M, Hassan C, Zullo A, Cerro P, Morini S. Palliation with oesophageal metal stent of pseudoachalasia from gastric carcinoma at the cardia: a case report. *Diagn Ther Endosc* 2009; **2009**: 791627 [PMID: 19746178 DOI: 10.1155/2009/791627]

P- Reviewers Lee YY, Meier PN, Shimatan T
S- Editor Wen LL L- Editor Roemmele A E- Editor Wu HL





Published by **Baishideng Publishing Group Co., Limited**
Flat C, 23/F., Lucky Plaza,
315-321 Lockhart Road, Wan Chai, Hong Kong, China
Fax: +852-65557188
Telephone: +852-31779906
E-mail: bpgoffice@wjgnet.com
<http://www.wjgnet.com>

